iris

paupière in



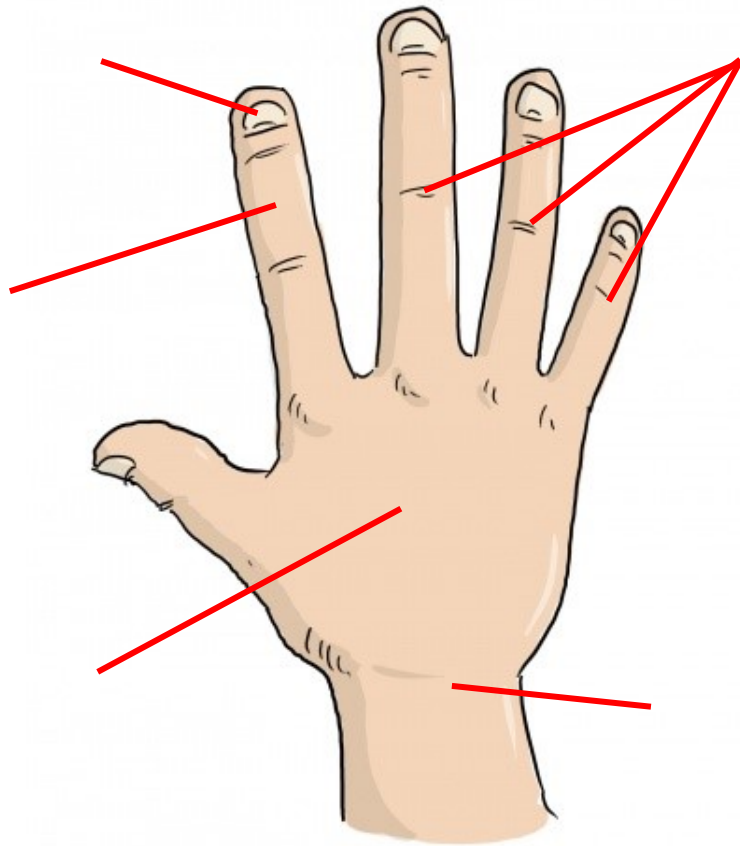

le dos de la main

ongle



phalanges



doigt

dos de la main



poignet







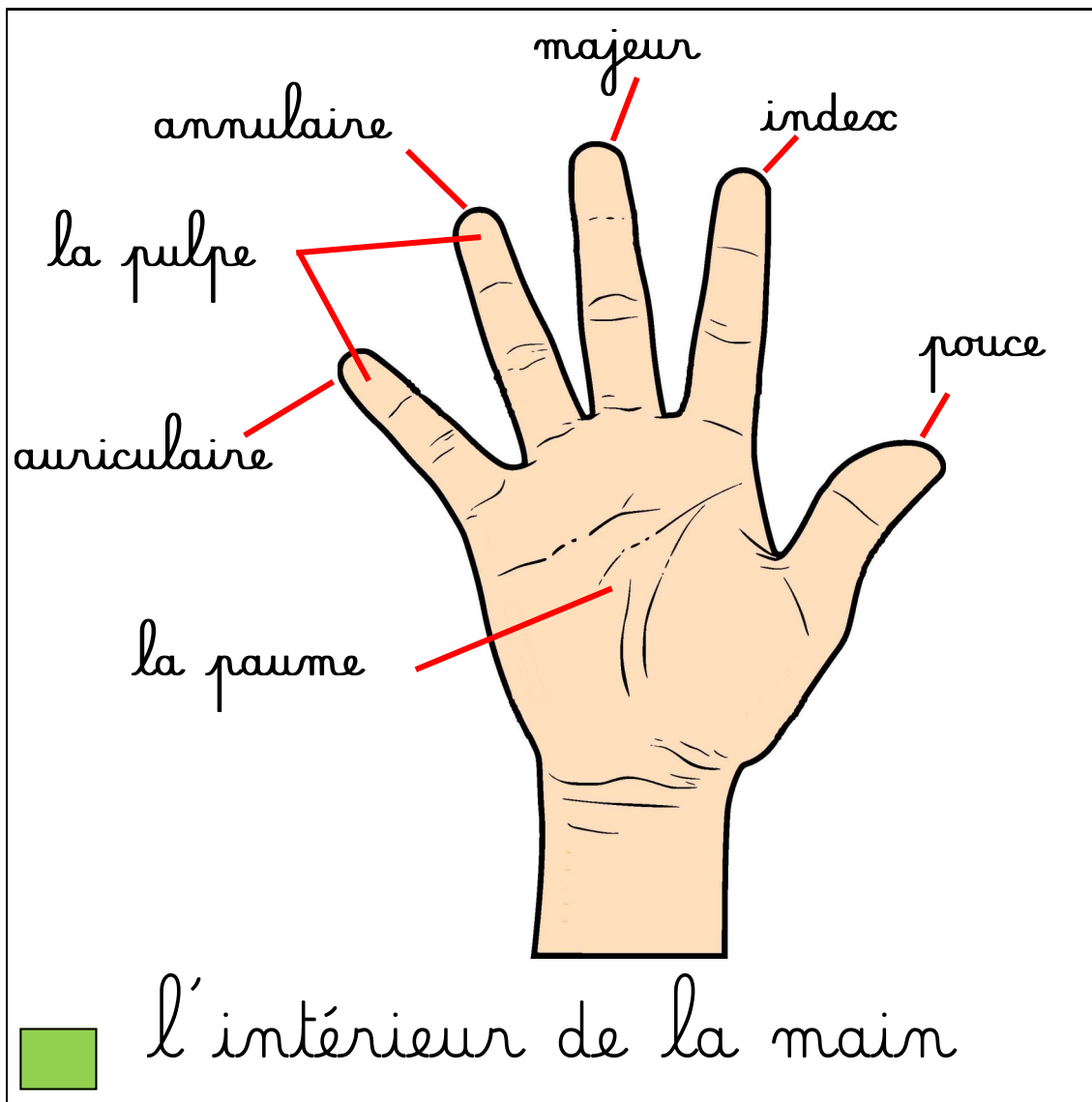

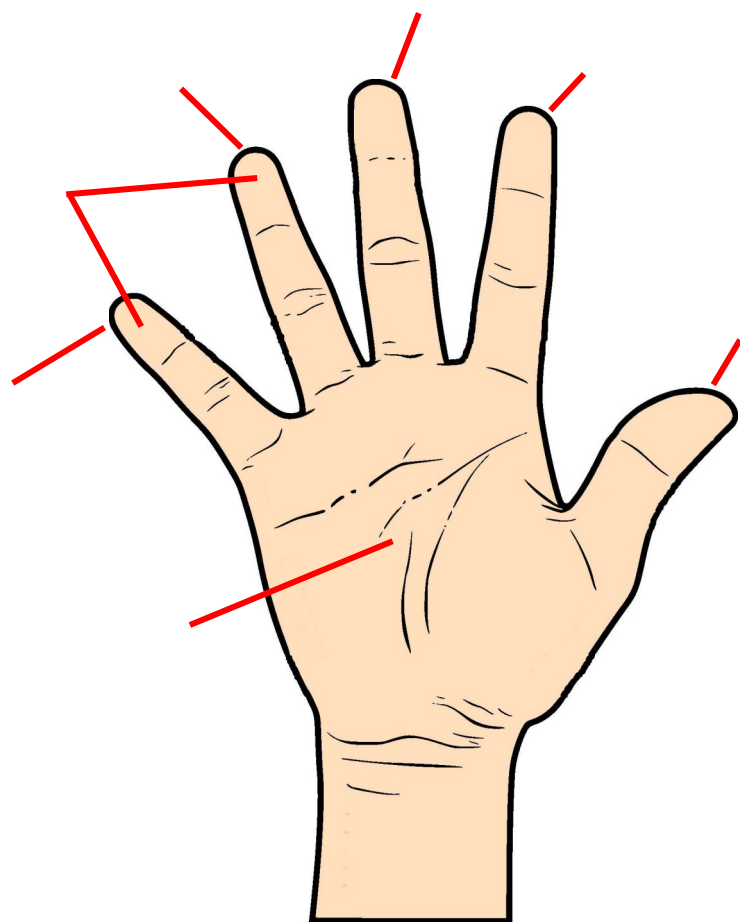

■ l'intérieur de la main

la paume



la pulpe



pouce



index



majeur

annulaire



auriculaire







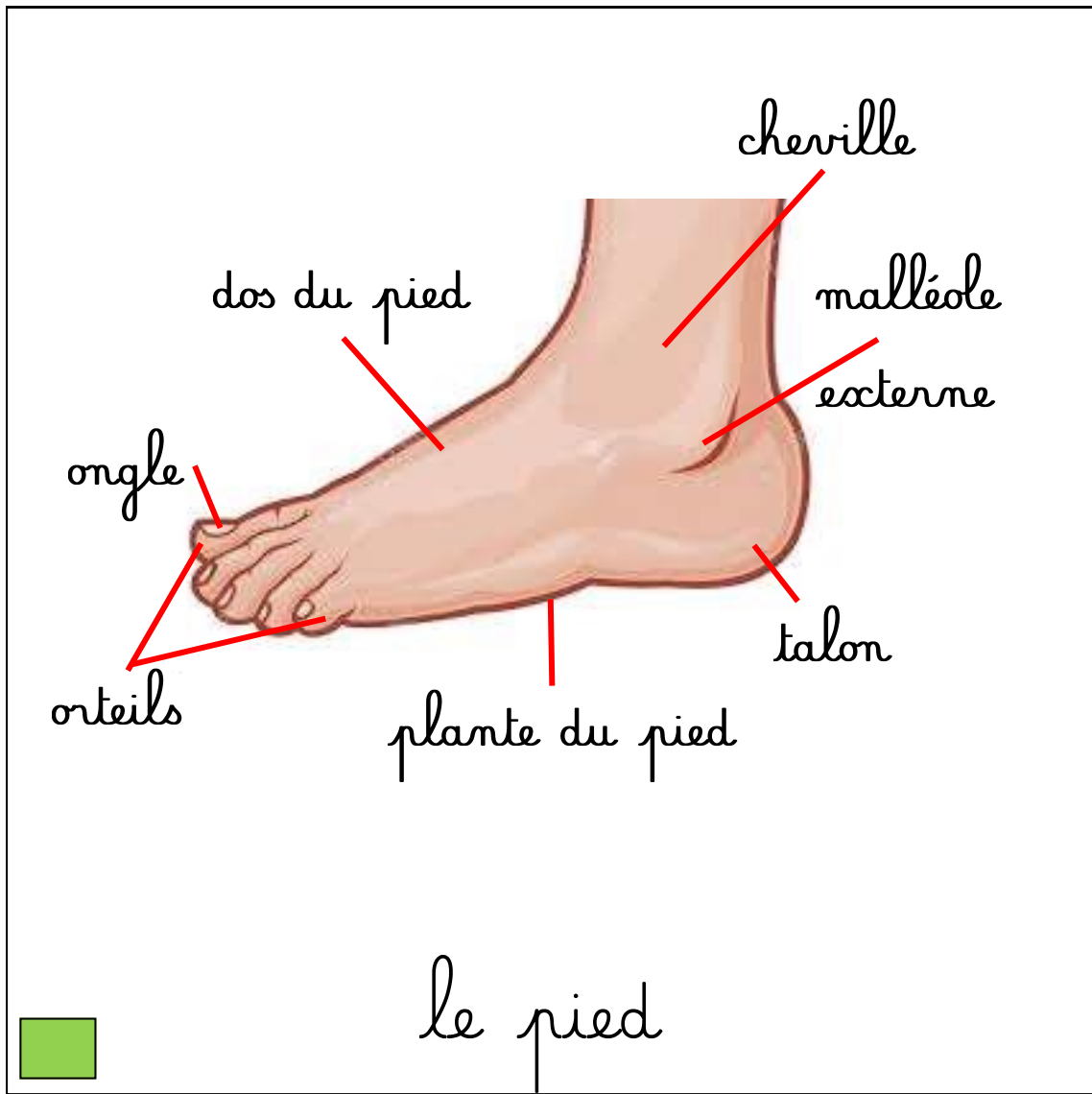

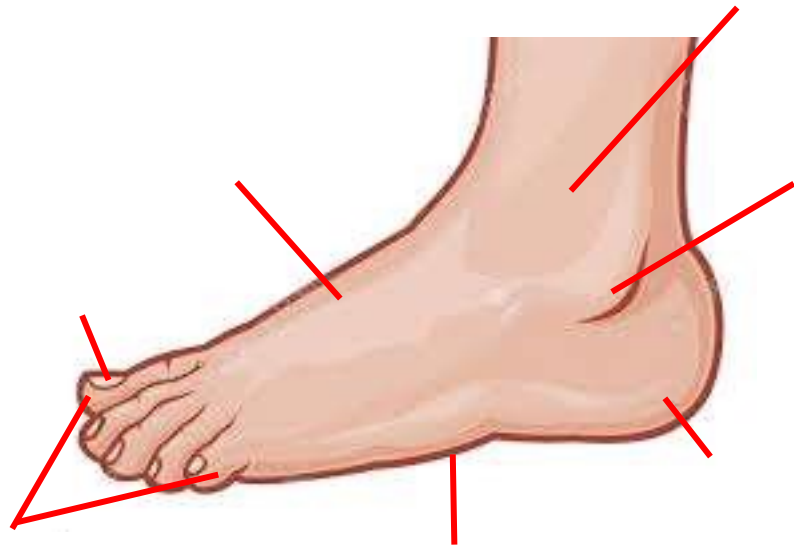

le pied

cheville

malleole externe

talon

plante du pied

orteils

ongle

dos du pied